Adenosquamöses Karzinom des ösophago-cardialen Übergangs

1. Falldemonstration
2. Männlich 70 Jahre alt
3. Resektate distaler Ösophagus und
Magenmanchette

kleinzellige Komponente eines
adenosquammösen Karzinoms
(Ösophagus.

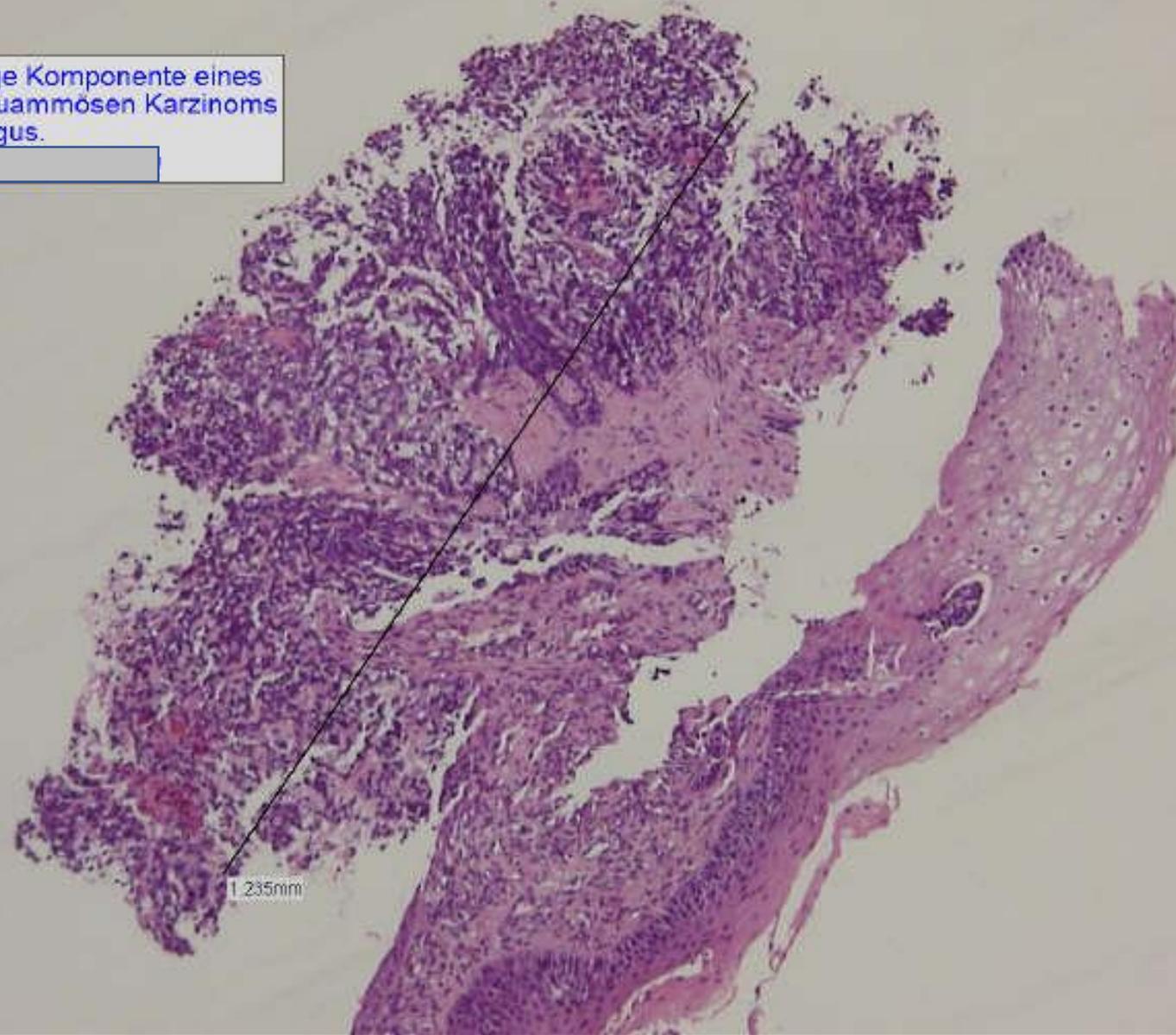

1.235mm



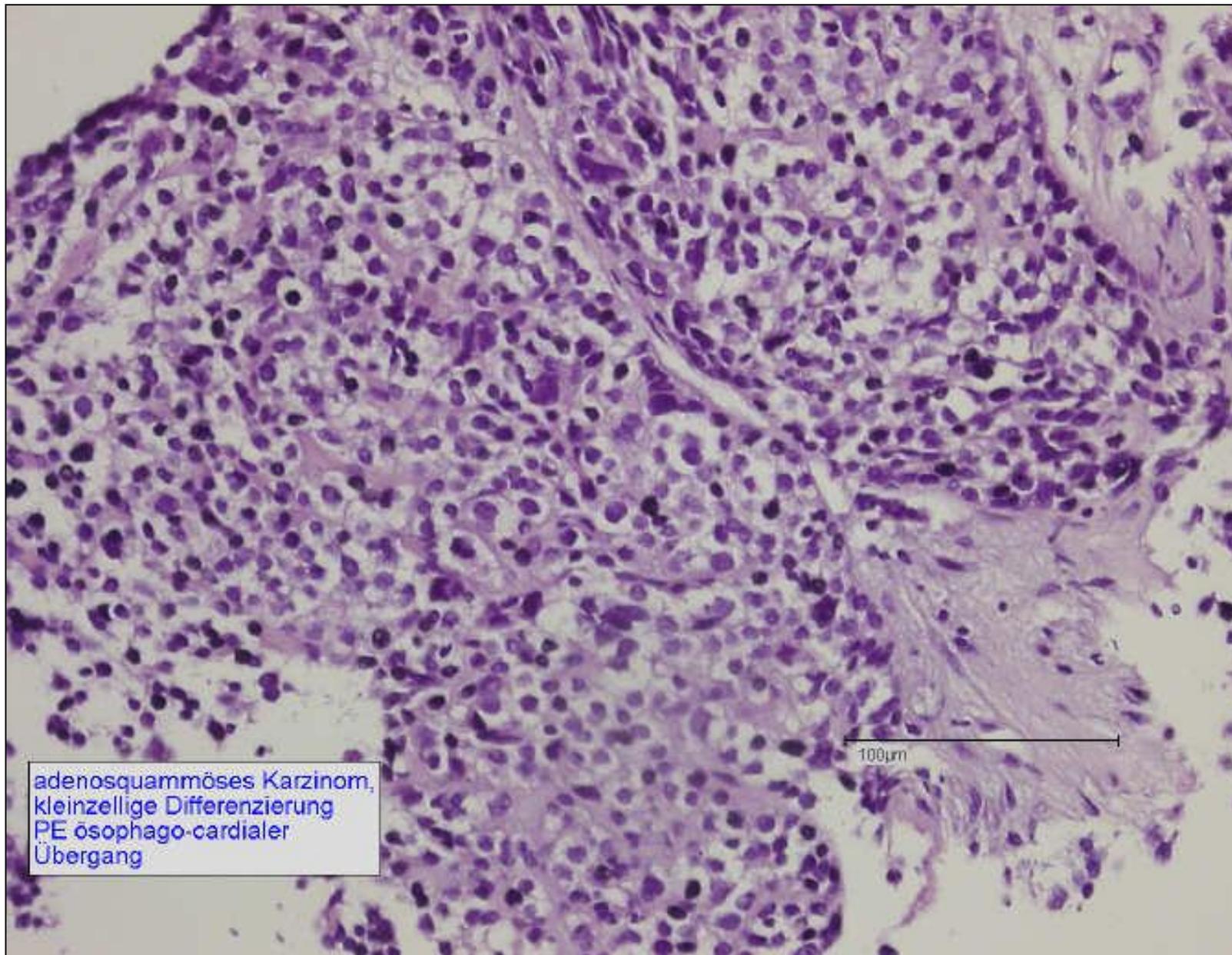

adenosquammöses Karzinom,
kleinzellige Differenzierung
PE ösophago-cardialer
Übergang

100µm

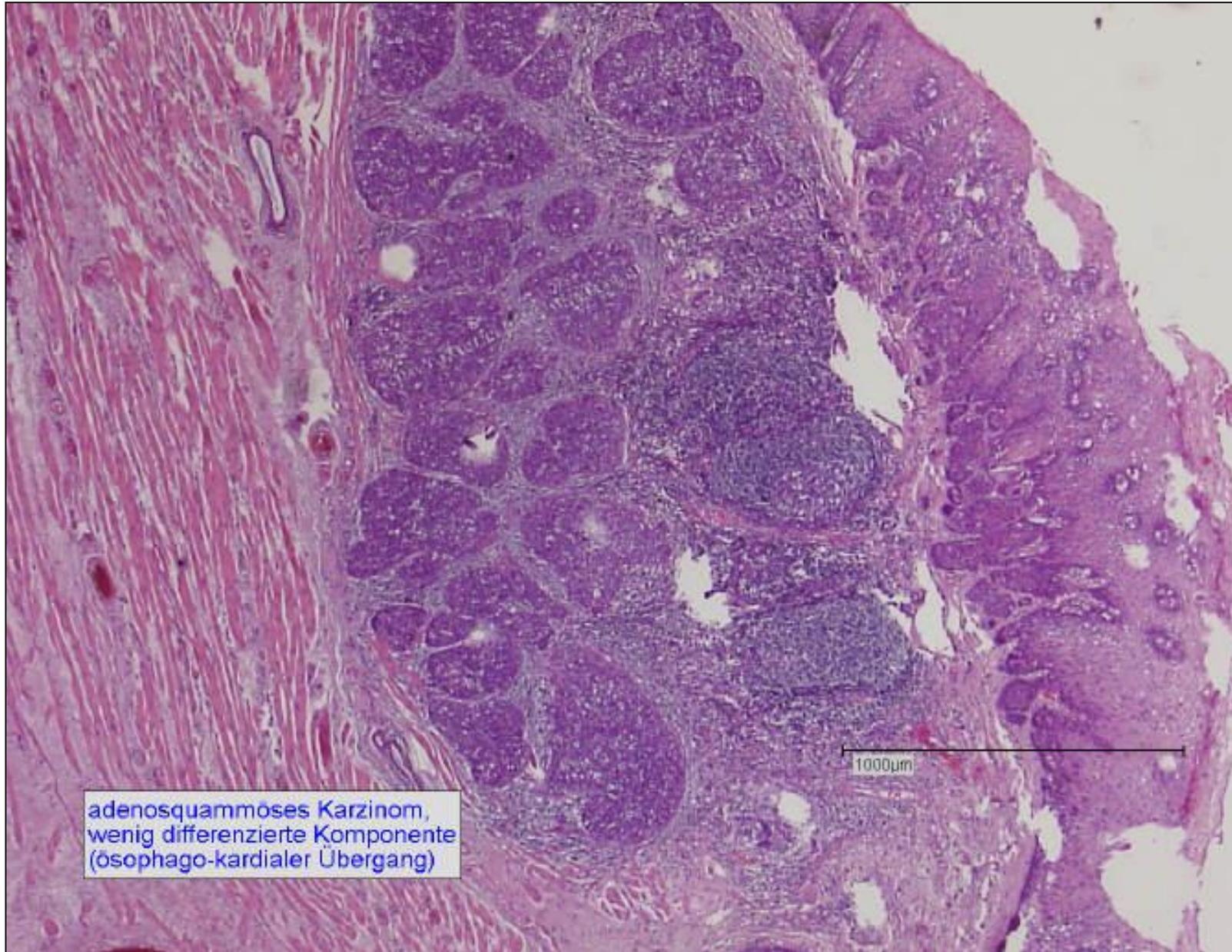

adenosquammöses Karzinom,
wenig differenzierte Komponente
(ösophago-kardialer Übergang)

adenosquammöses Karzinom,
wenig differenzierte Komponente
(ösophago-kardialer Übergang)



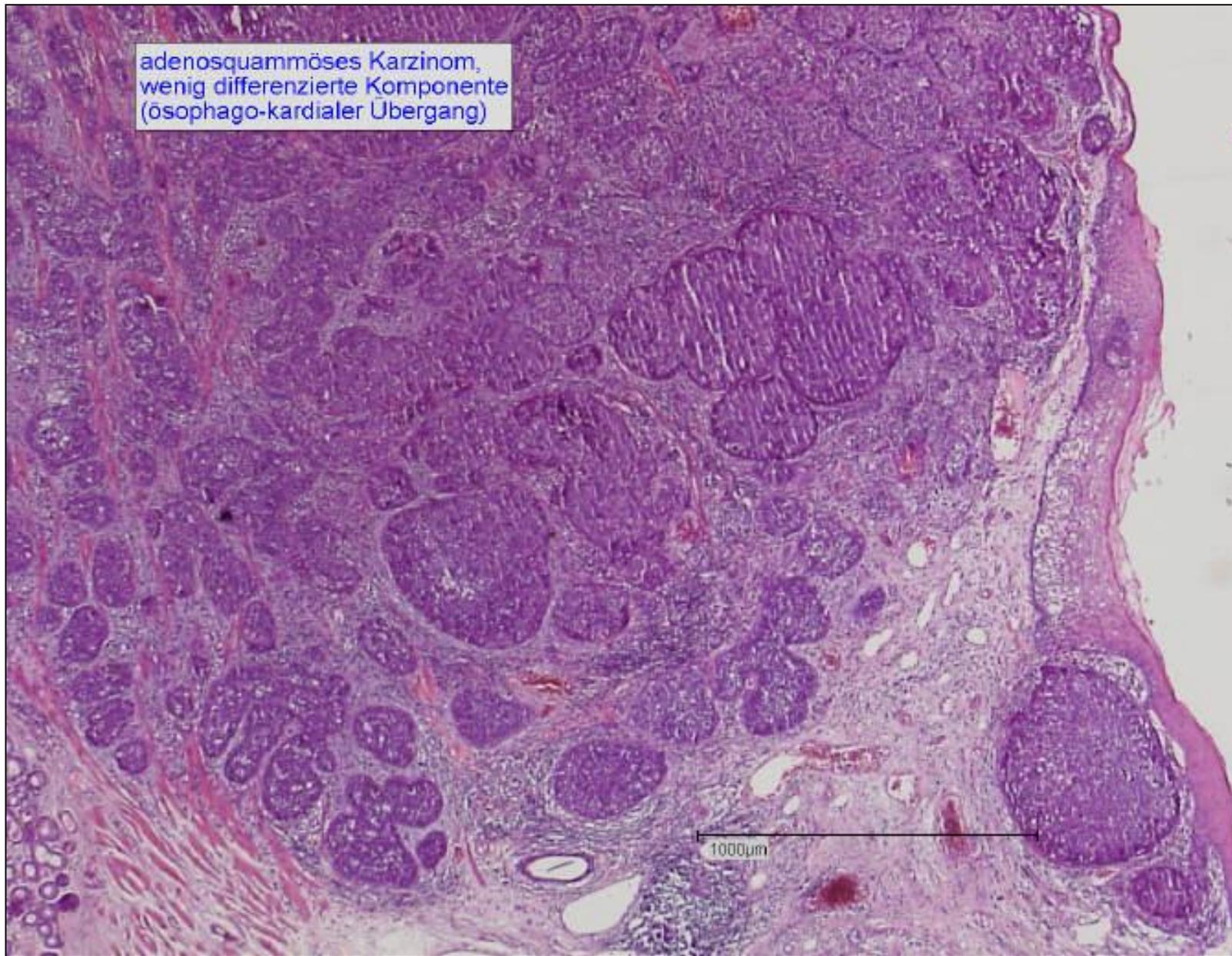

1000µm

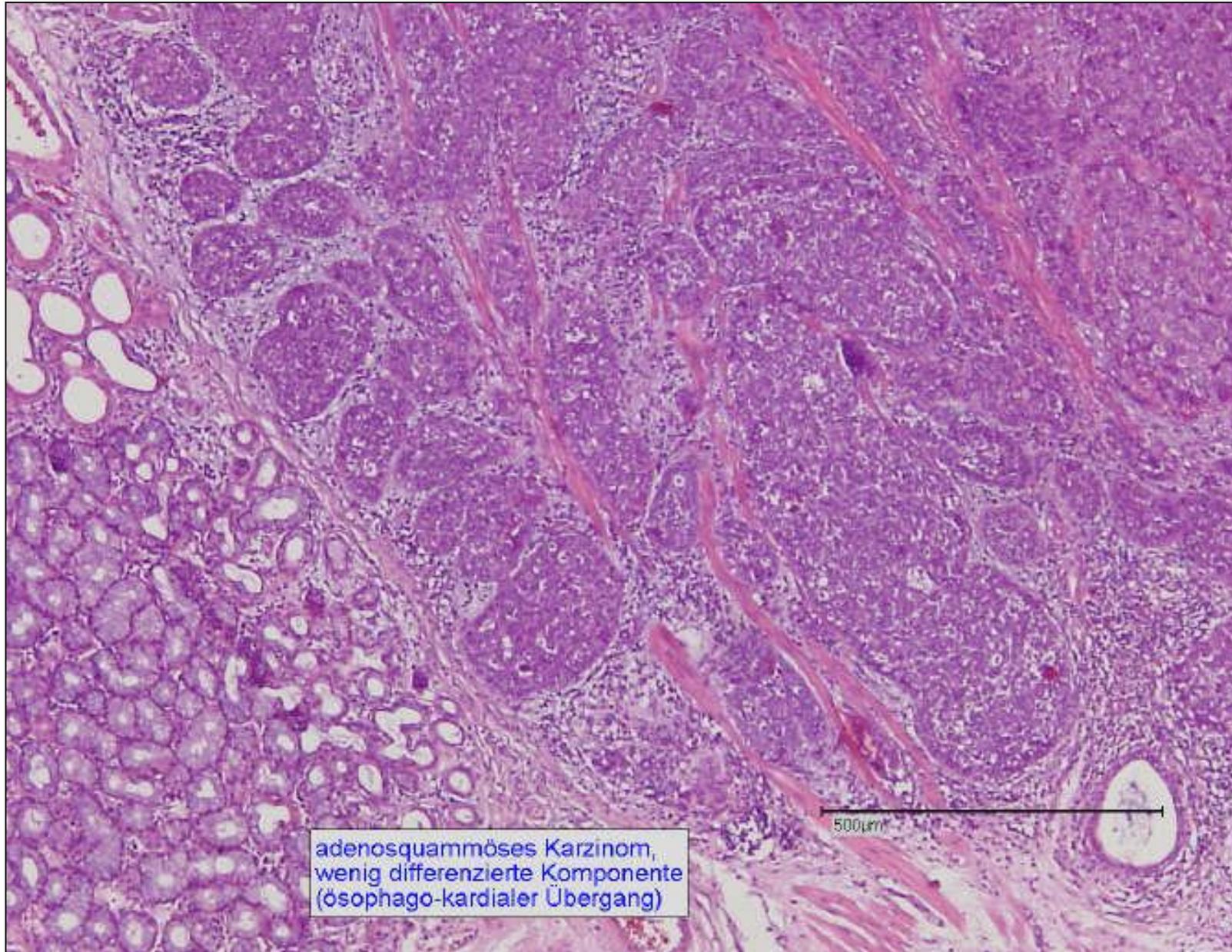

adenosquammöses Karzinom,
wenig differenzierte Komponente
(ösophago-kardialer Übergang)



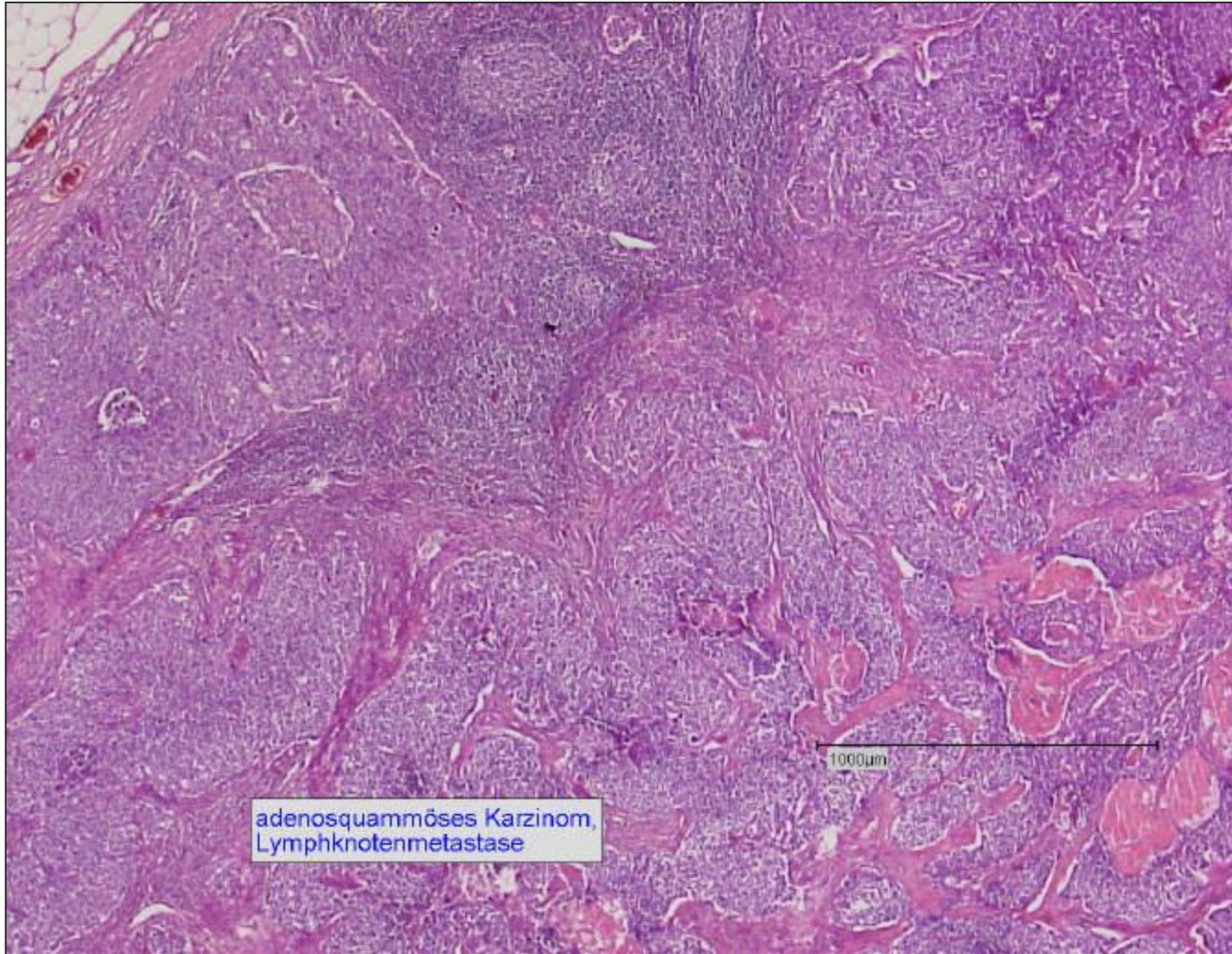

adenosquammöses Karzinom,
Lymphknotenmetastase

adenosquammöses Karzinom,
adenoide Differenzierung
Lymphknotenmetastase

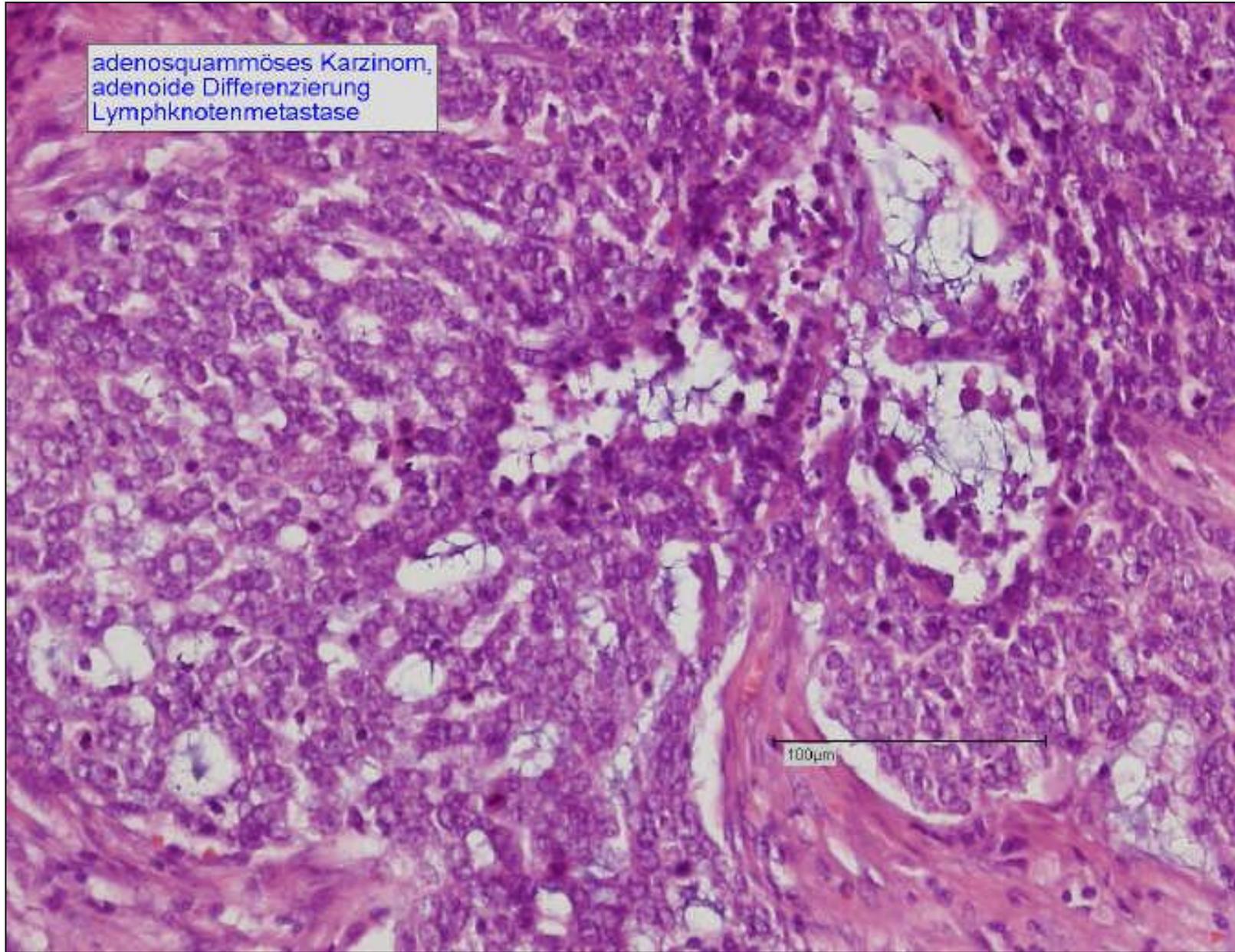

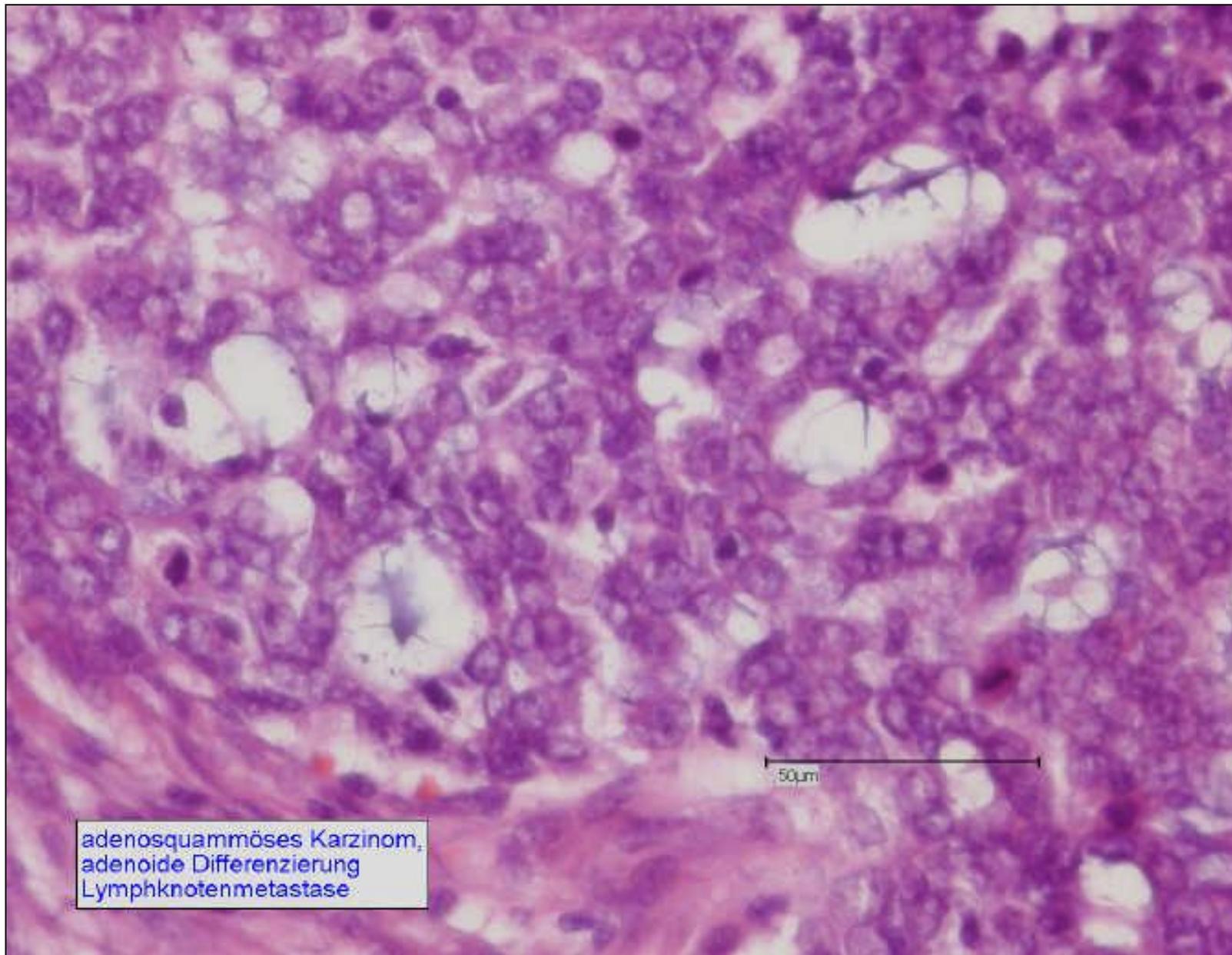

adenosquammöses Karzinom,
adenoide Differenzierung
Lymphknotenmetastase



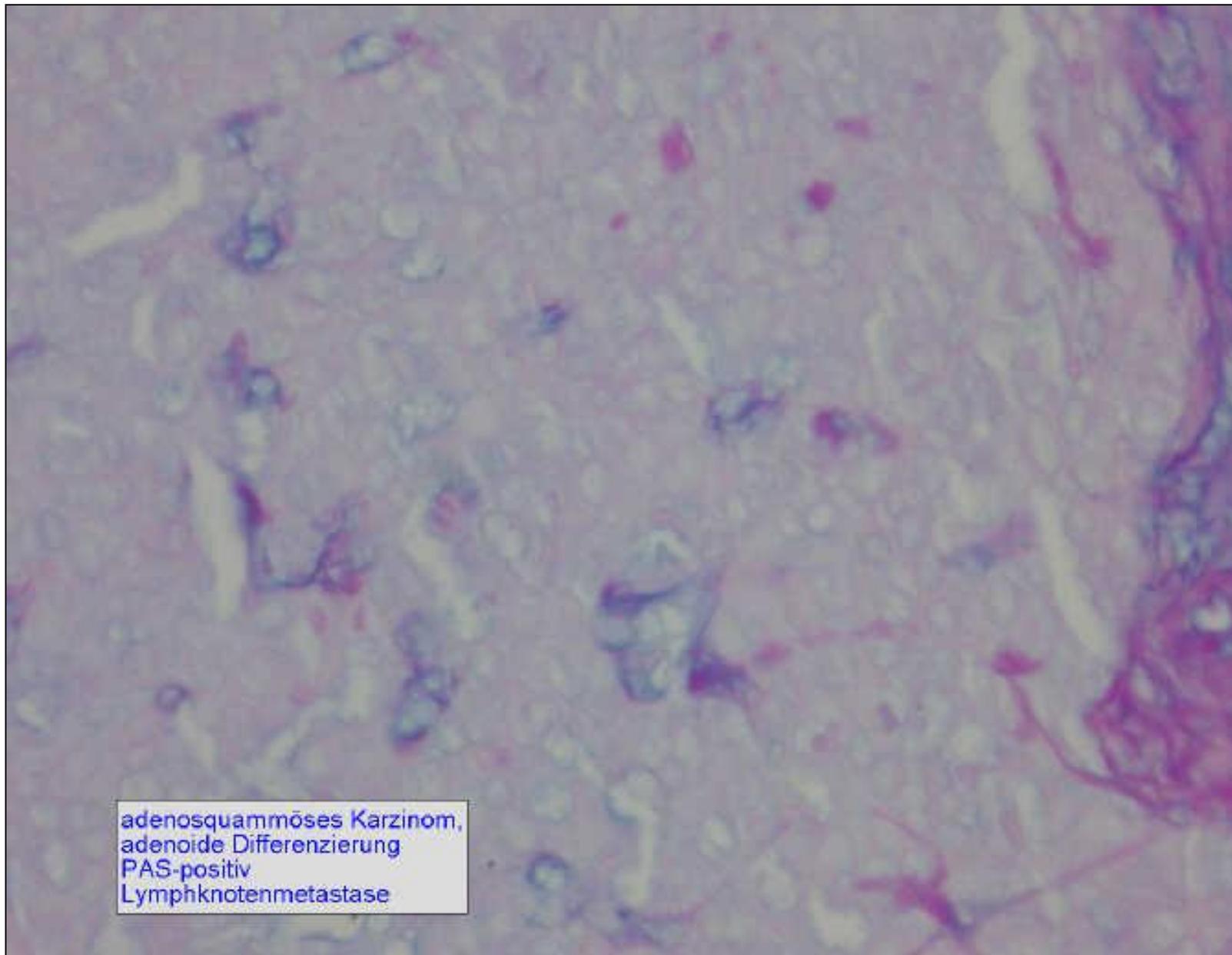

adenosquammöses Karzinom,
adenoide Differenzierung
PAS-positiv
Lymphknotenmetastase



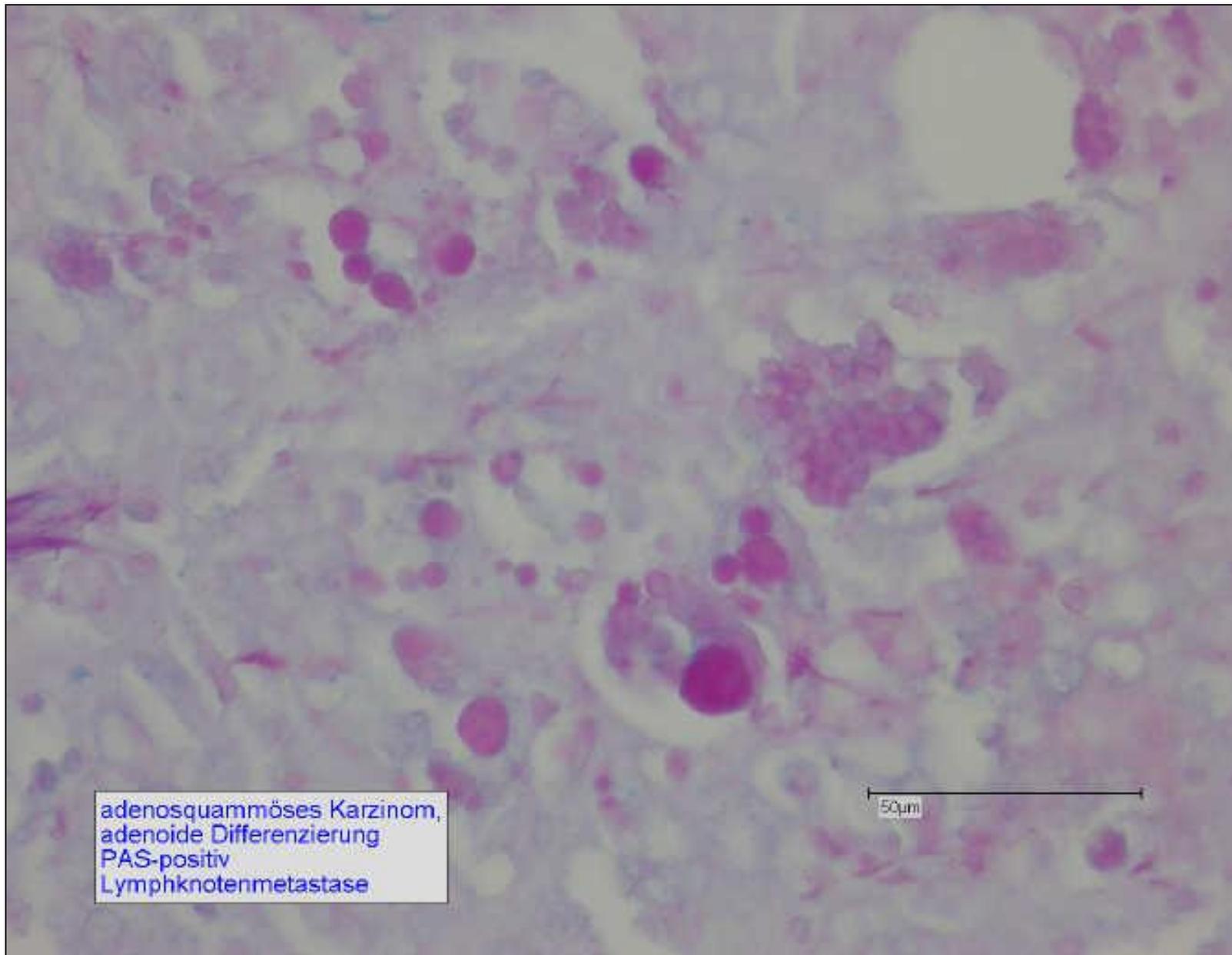

adenosquammöses Karzinom,
adenoide Differenzierung
PAS-positiv
Lymphknotenmetastase

50µm

